THOUTREDDY DAMODHARREDDY 31/01/2021 11:54:57

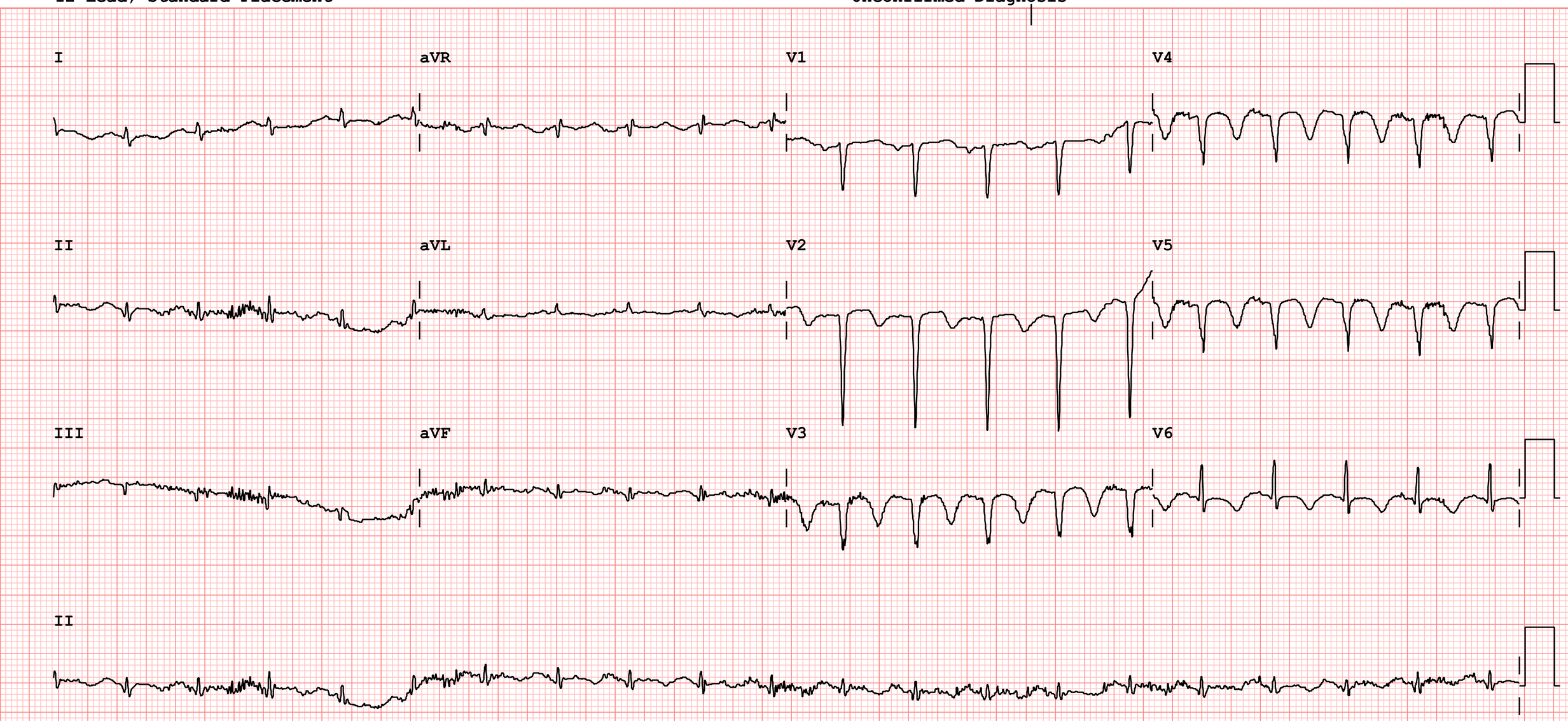
56 Years Male SRINIVASA HEART CENTRE,HNK,WGL.

Rate	123	. SINUS TACHYCARDIA.....rate> 99
RR	488	. PROBABLE LEFT ATRIAL ENLARGEMENT.....P >50mS, <-0.10mV V1
PR	128	. BORDERLINE IVCD WITH LAD.....QRSd >112mS, axis(-90,-30)
QRSD	114	. ANTEROLATERAL INFARCT, AGE INDETERMINATE.....Q >35mS, flat/neg T, V3-V6,I,aVL
QT	376	. ABNORMAL T, CONSIDER ISCHEMIA, LATERAL LEADS.....T <-0.20mV, I aVL V5 V6
QTcB	538	. PROLONGED QT INTERVAL.....QTc >500mS
QTcF	478	. BASELINE WANDER IN LEAD(S) V1
--AXIS--		
P	69	
QRS	-67	
T	207	

- ABNORMAL ECG -

12 Lead; Standard Placement

Unconfirmed Diagnosis



Device: Speed: 25 mm/sec Limb: 10 mm/mV Chest: 10.0 mm/mV F 60~ 0.15-150 Hz 100B CL P?